PEER REVIEWED | OPEN ACCESS

A rare cause of oropharyngeal dysphagia: Multiple myeloma

Shah Kaivan, Chaubal Alisha, Patel Ruchir, Pandey Vikas, Ingle Meghraj, Sawant Prabha

ABSTRACT

Dysphagia is one of the common clinical conditions. It could be due to variety of disorders including benign and malignant causes. In old age, dysphagia is a commonly due to malignant cause and carcinoma of esophagus is the most common cause. Our patient presented to us with dysphagia with normal esophagogastroduodenoscopy and ultimately found to have multiple myeloma. Dysphagia in multiple myeloma is commonly due to esophageal amyloidosis but biopsy of esophagus in our patient was normal. We attributed dysphagia to macroglossia.

Keywords: Amyloidosis, Dysphagia, Multiple myeloma

How to cite this article

Kaivan S, Alisha C, Ruchir P, Vikas P, Meghraj I, Prabha S. A rare cause of oropharyngeal dysphagia: A multiple myeloma. Edorium J Gastroenterol 2016;3:3–6.

Shah Kaivan ¹, Chaubal Alisha², Patel Ruchir², Pandey Vikas¹, Ingle Meghraj³, Sawant Prabha⁴

<u>Affiliations:</u> ¹DM Gastroenterology, Assistant professor Department of Gastroenterology LTMMC & LTMGH, Sion, Mumbai, Maharashtra, India; ²MD Medicine, 2nd Year Resident, Department of Gastroenterology LTMMC & LTMGH, Sion, Mumbai Maharashtra, India; ³DNB gastroenterology, Associate Professor, Department of Gastroenterology LT-MMC & LTMGH, Sion, Mumbai, Maharashtra, India; ⁴MD medicine, Professor and Head, Department of Gastroenterology LTMMC & LTMGH, Sion, Mumbai, Maharashtra, India.

<u>Corresponding Author:</u> Kaivan Shah, Room No 13 Endoscopy Room, College Building First Flour, Sion Hospital, Mumbai, Maharashtra, India; Email: drkaivanshah26@gmail.com

Received: 27 May 2016 Accepted: 24 August 2016 Published: 20 September 2016 Article ID: 100006G01SK2016

doi:10.5348/g01-2016-6-CR-2

INTRODUCTION

Dysphagia is a common clinical condition more frequently encountered in old age. It can be mechanical dysphagia due to malignancy or it could be due to motility disorder like achalasia. Multiple myeloma is a rare plasma cell disorder which rarely present as dysphagia. Dysphagia in multiple myeloma could be due to secondary amyloidosis. Amyloidosis can cause dysphagia due to macroglossia [1], external compression by an amyloid goitre [2] or infiltration of the lower esophageal sphincter causing pseudoachalasia [3].

CASE REPORT

A 62-year-old female was presented to us with the chief complaint of dysphagia since six months. This was also accompanied by slurring of speech and significant weight loss of about 20 kilograms. The dysphagia was more to solids than liquids but was not associated with any regurgitation or chest pain or any manoeuvres for aiding swallowing of food. There was no history of cough, neck swelling. Patient localized the dysphagia to her throat. She was treated for leprosy one year back based on findings of a hypoaesthetic patch on the lateral side of her leg.

On examination patient had pallor and macroglossia. Systemic examination was normal. On investigating she was found to have a hemoglobin of 9.2 mg/dL with an mean corpuscular volume of 72 femtolitres. Renal and liver function tests were normal. Thyroid function tests were normal. Chest X-ray showed cardiomegaly. Oesophagogastroduodenoscopy was done which showed a small hiatus hernia. Esophageal manometry was performed which showed a hypotensive lower esophageal sphincter. Computed tomography (CT) scan of chest with oral and intravenous contrast was done which showed 5 mm thickening of lower esophagus (Figure 1). Multiple lytic lesions were seen in the base of skull, spine, pelvic bones (Figure 2).

Lower esophageal biopsy was normal and negative for amyloid by Hematoxylin and Eosin and Congo red staining. Based on CT findings, we evaluated the patient for leukemia, multiple myeloma or a primary carcinoma with bone metastasis. Peripheral smear examination was normal. Whole body positron emission tomography scan was negative for malignancy. Serum protein electrophoresis and urine for Bence Jones proteins were negative for myeloma. Biopsy of the bone lytic lesion showed small clusters of round cells with a plasmacytoid appearance. Immunohistochemistry was positive for multiple myeloma. We suspected the dysphagia to be secondary to amyloidosis. Patient was not willing for a tongue biopsy. Based on ultrasonography findings of

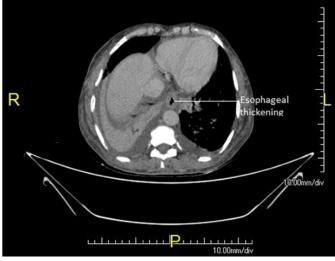

Figure 1: Computed tomography scan of thorax showing esophageal thickening.

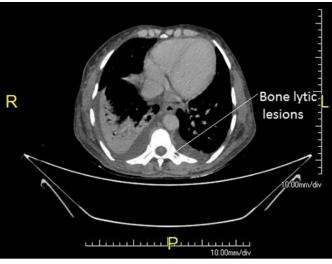

Figure 2: Computed tomography scan of thorax showing lytic lesions in vertebra.

enlarged kidneys and 24 hour urine protein levels of 514 mg/dl renal biopsy was performed which was positive for amyloid. Patient was started on a bortezomib/ melphalan/ prednisolone based regimen but succumbed due to cardiac failure during chemotherapy with in a few weeks.

DISCUSSION

Multiple myeloma is a neoplastic plasma-cell disorder that is characterized by clonal proliferation of malignant plasma cells in the bone marrow, monoclonal protein in the blood or urine, and associated organ dysfunction [4]. The median age at diagnosis is approximately 70 years. The diagnosis of myeloma is based on the presence of at least 10% clonal bone marrow plasma cells and monoclonal protein in serum or urine. In patients with true nonsecretory myeloma, the diagnosis is based on the presence of 30% monoclonal bone marrow plasma cells or a biopsy-proven plasmacytoma[5]. Myeloma is classified as asymptomatic or symptomatic, depending on the absence or presence of myeloma-related organ or tissue dysfunction, including hypercalcemia, renal insufficiency, anemia, and bone disease [6]. Anemia is present in about 73% of patients at diagnosis, is generally related to myeloma marrow infiltration or renal dysfunction [7]. Bony lesions develop in almost 80% of patients with newly diagnosed disease [8]. Multiple myeloma presenting as dysphagia is extremely rare and is secondary to either amyloidosis or due to an extramedullary plasmacytoma involving the pharynx or esophagus [9].

Amyloidosis can cause dysphagia due to macroglossia [1], external compression by an amyloid goitre [2] or infiltration of the lower esophageal sphincter causing pseudoachalasia [3]. Amyloid can cause infiltration of the smooth muscle of the esophagus causing pseudoachalasia which is detected on esophageal manometry by a weak peristalsis of the esophagus and poor relaxation of the lower esophageal sphincter. Endoscopic findings may be ulcerative, protusions or scirrhous. Biopsy of the esophagus may be positive for amyloid deposition in the muscularis mucosae and submucosa [10].

In view of CT findings of thickening of lower esophagus patient was subjected to lower esophageal biopsy. However, biopsy was negative for amyloid. Esophageal manometry was done which was not suggestive of achalasia. Hence we had hyothesised that the dysphagia was secondary to macroglossia. Presence of amyloid was confirmed on kidney biopsy as patients had enlarged kidneys and proteinuria. The patient was started on chemotherapy for multiple myeloma. Macroglossia can be managed with subtotal glossectomy if it is severely symptomatic causing dysphagia or stridor, albeit with a high bleeding risk [11]. However, our patient succumbed while on chemotherapy.

CONCLUSION

Dysphagia is one of the common clinical condition. After ruling out common cause rare causes should be looked for. The whole clinical scenario should be kept in mind while evaluating any patient with dysphagia.

Author Contributions

Kaivan Shah – Substantial contributions to conception and design, Acquisition of data, Analysis and interpretation of data, Drafting the article, Revising it critically for important intellectual content, Final approval of the version to be published

Alisha Chaubal – Analysis and interpretation of data, Revising it critically for important intellectual content, Final approval of the version to be published

Ruchir Patel – Analysis and interpretation of data, Revising it critically for important intellectual content, Final approval of the version to be published

Vikas Pandey – Analysis and interpretation of data, Revising it critically for important intellectual content, Final approval of the version to be published

Meghraj Ingle – Analysis and interpretation of data, Revising it critically for important intellectual content, Final approval of the version to be published

Prabha Sawant – Analysis and interpretation of data, Revising it critically for important intellectual content, Final approval of the version to be published

Guarantor

The corresponding author is the guarantor of submission.

Conflict of Interest

Authors declare no conflict of interest.

Copyright

© 2016 Kaivan Shah et al. This article is distributed under the terms of Creative Commons Attribution License which permits unrestricted use, distribution and reproduction in any medium provided the original author(s) and original publisher are properly credited. Please see the copyright policy on the journal website for more information.

REFERENCES

- Tabbarah K, Madden J, Bedlack RS. Dysarthria and dysphagia from light chain amyloidosis. Neurology 2005 Nov 22;65(10):1671.
- 2. Di Crescenzo V, Garzi A, Petruzziello F, et al. Nodular goiter with amyloid deposition in an elderly patient: fine-needle cytology diagnosis and review of the literature. BMC Surg 2013;13 Suppl 2:S43.
- 3. Lazaraki G, Nakos A, Katodritou E, et al. A rare case of multiple myeloma initially presenting with pseudoachalasia. Dis Esophagus 2009;22(6):E21-4.

- 4. Kyle RA, Rajkumar SV. Multiple myeloma. N Engl J Med 2004 Oct 28;351(18):1860–73.
- 5. Durie BG, Kyle RA, Belch A, et al. Myeloma management guidelines: A consensus report from the Scientific Advisors of the International Myeloma Foundation. Hematol J 2003;4(6):379–98.
- 6. Kyle RA, Rajkumar SV. Criteria for diagnosis, staging, risk stratification and response assessment of multiple myeloma. Leukemia 2009 Jan;23(1):3–9.
- 7. Birgegård G, Gascón P, Ludwig H. Evaluation of anaemia in patients with multiple myeloma and lymphoma: Findings of the European Cancer Anaemia Survey. Eur J Haematol 2006 Nov;77(5):378–86.
- Kyle RA, Gertz MA, Witzig TE, et al. Review of 1027 patients with newly diagnosed multiple myeloma. Mayo Clin Proc 2003 Jan;78(1):21–33.
- 9. Zhou Y, Xu X, Xu L, et al. Treatment of primary isolated extramedullary plasmacytoma of esophagus with endoscopic submucosal dissection. Clin Gastroenterol Hepatol 2012 Mar;10(3):e21–2.
- 10. Katoh N, Matsuda M, Ikeda S. Clinical, endoscopic, and histopathological features of localized immunoglobulin light chain (AL) amyloidosis in the gastrointestinal tract. Amyloid 2015;22(4):254–6.
- 11. Pau M, Reinbacher KE, Feichtinger M, Kärcher H. Surgical treatment of macroglossia caused by systemic primary amyloidosis. Int J Oral Maxillofac Surg. 2013 Feb;42(2):294–7.

EDORIUM Journals

Access full text article on other devices



Access PDF of article on other devices

